

# RADIODERMATITIS

ERIC ROOVERS

SPECIALISED WOUND CARE NURSE, MIDDELHEIM, ZNA, ANTWERP, BELGIUM

## Medical History

84-year-old man with right-sided pyriform sinus SCC.  
Acute radiation reaction.



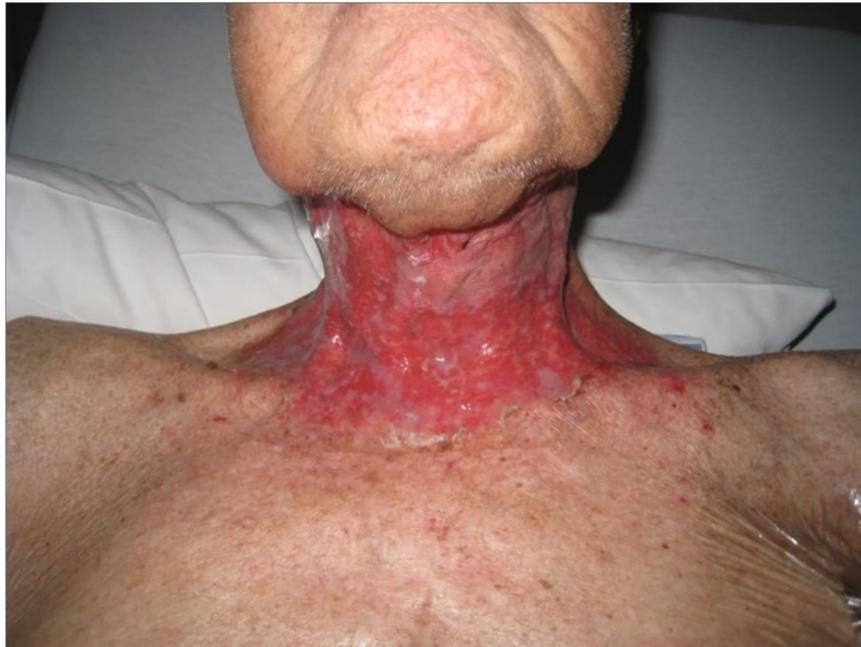

28/08/2010: start of Flaminal® Hydro +  
non-sticky end bandage

T: painful red wound bed

I: risk of infection due to reduced immunity

M: moderate exudate

E: delineated wound edges



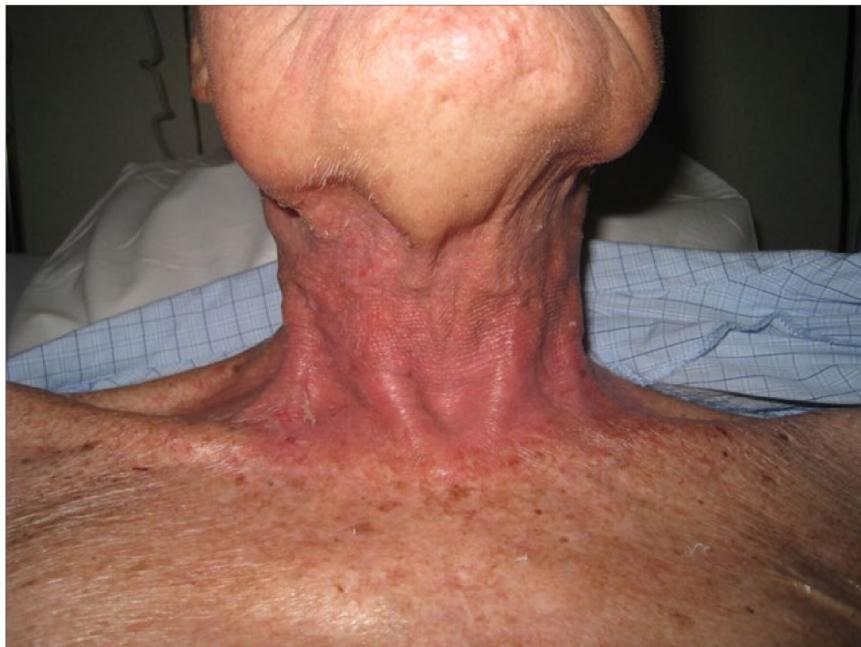

30/08/2010

T: healed in 2 days

I: no infection

M: wound healed

E: wound healed

Further skin hydration with Flamigel®.